

Knee

Weight-Bearing Upright MRI Images

MEDSERENA Upright MRI Centre

Head office: 114a Cromwell Road | Kensington | London SW7 4ES

Tel: 020 7370 6003 | Fax: 020 7373 0339 | Web: www.trulyopenmri.com

T2 Weighted



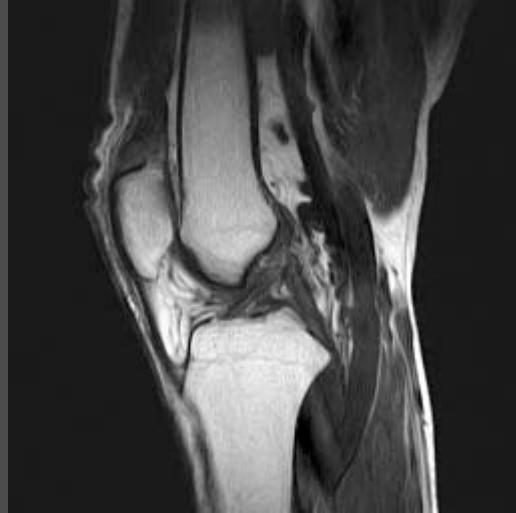

Fat Suppression



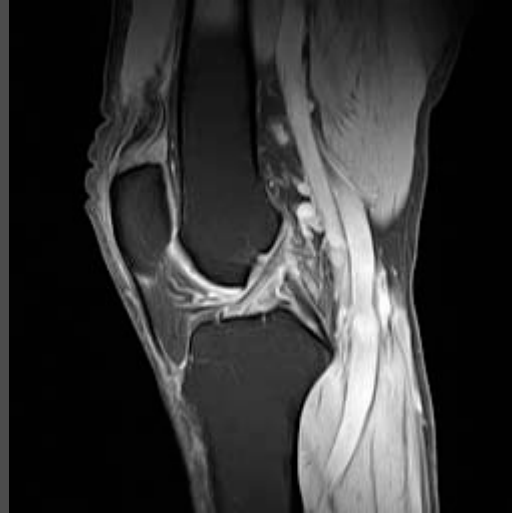

Water Suppression



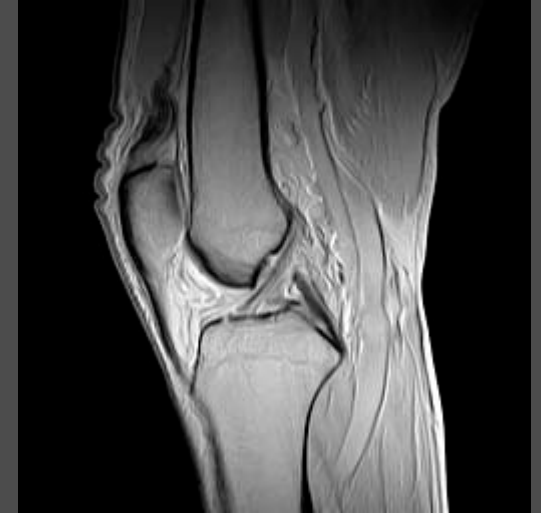

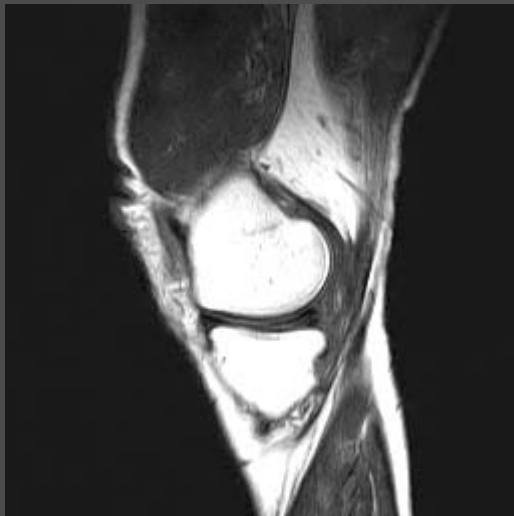

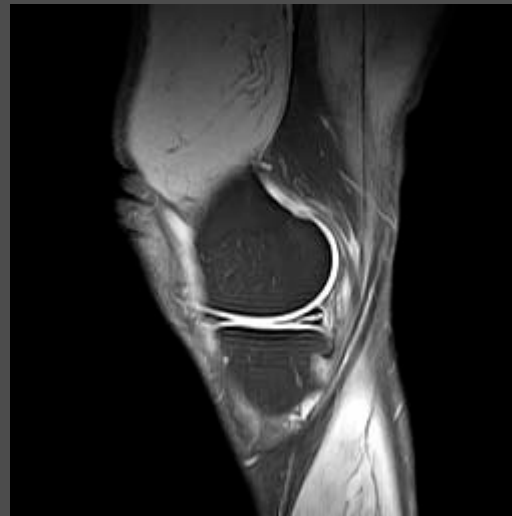

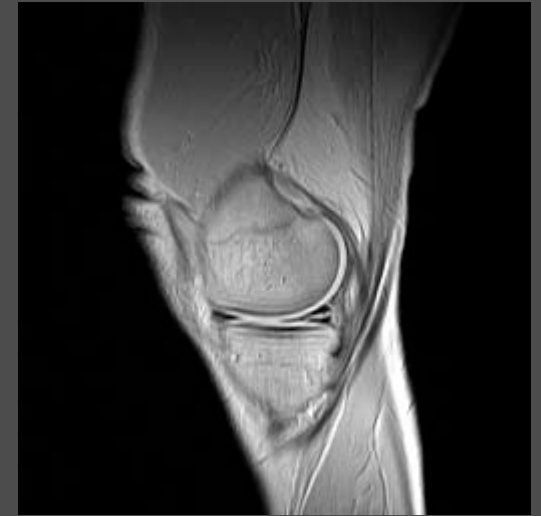

Smith/Carter Fat and Water separation imaging sequence

Osteochondritis Dessicans

T2 Weighted

Fat Suppressed

Water Suppressed

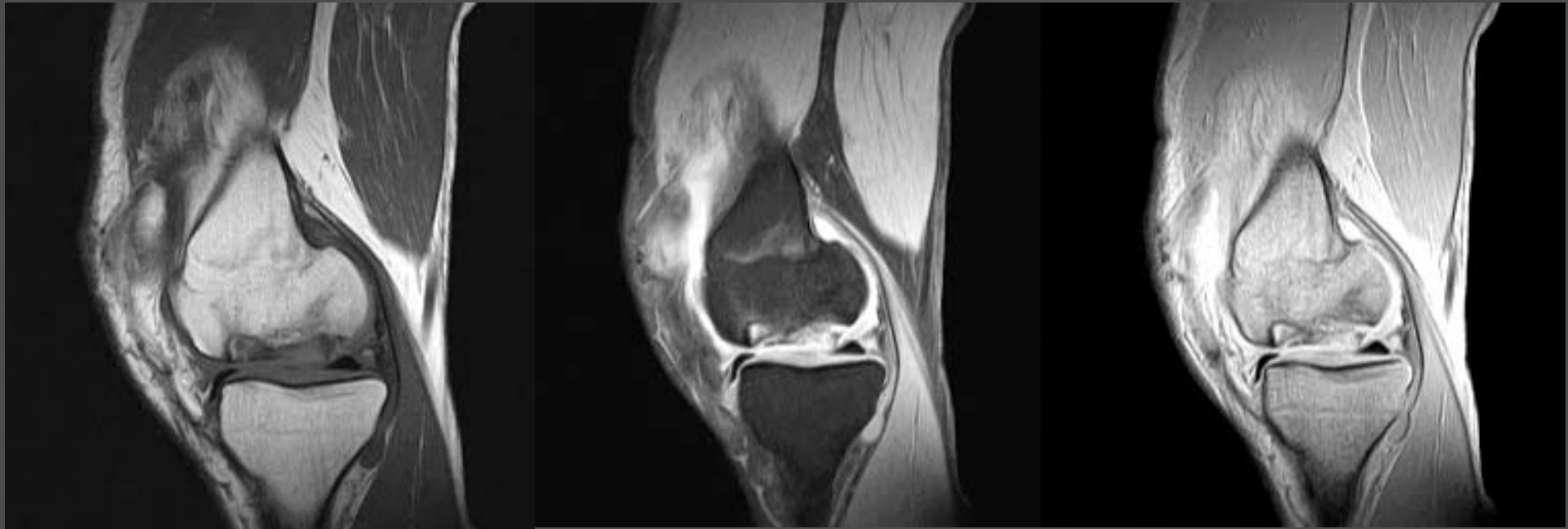

Smith/Carter Fat and Water separation imaging sequence

Patellar tendinitis

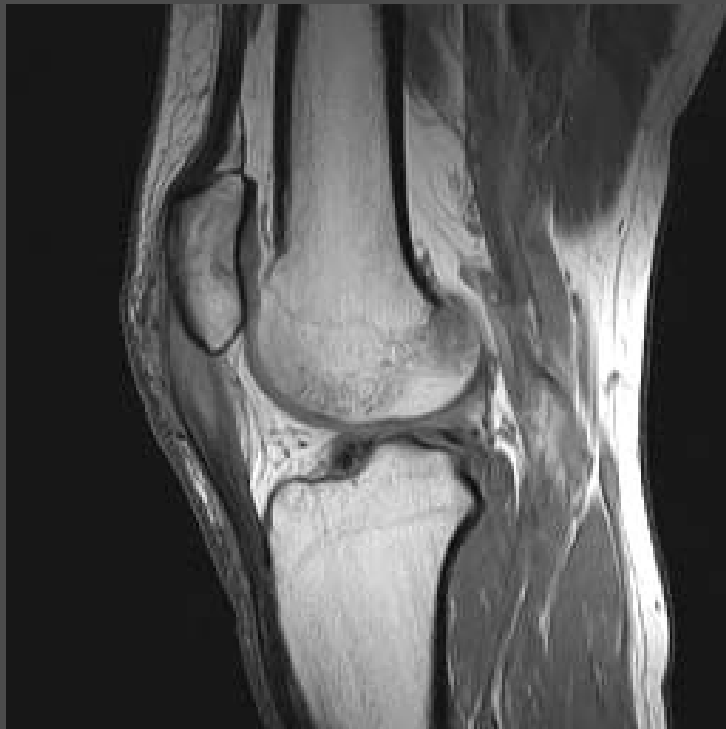

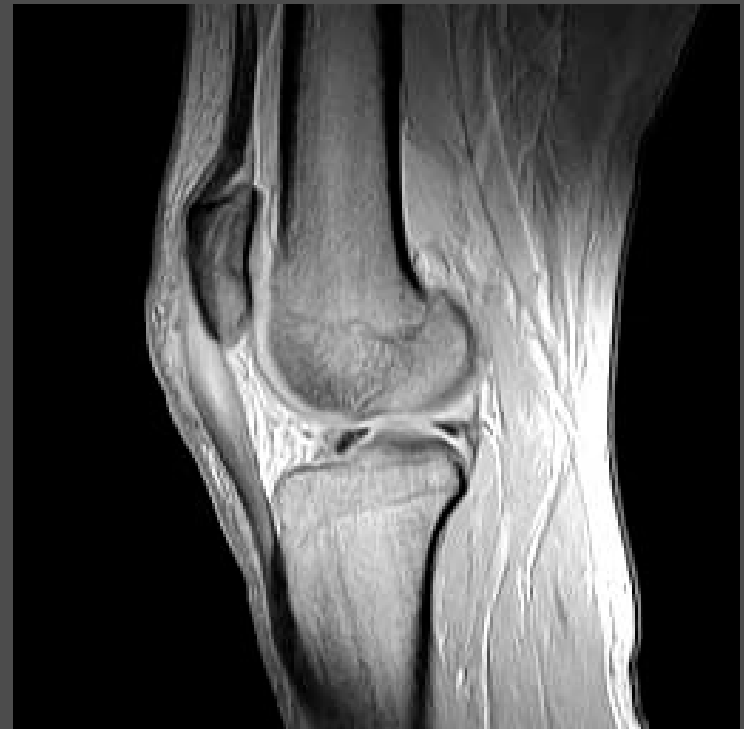

Sequestered osteochondral fragment



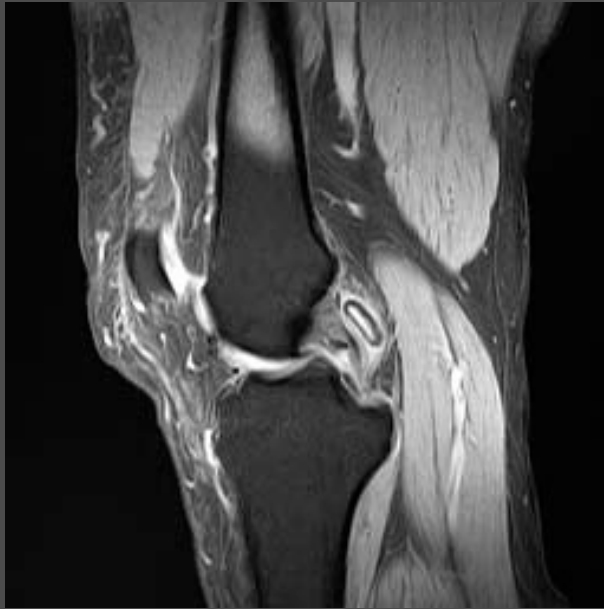

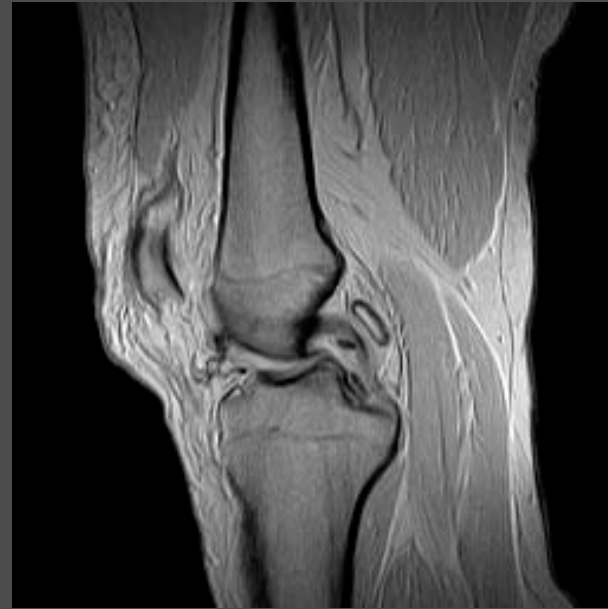

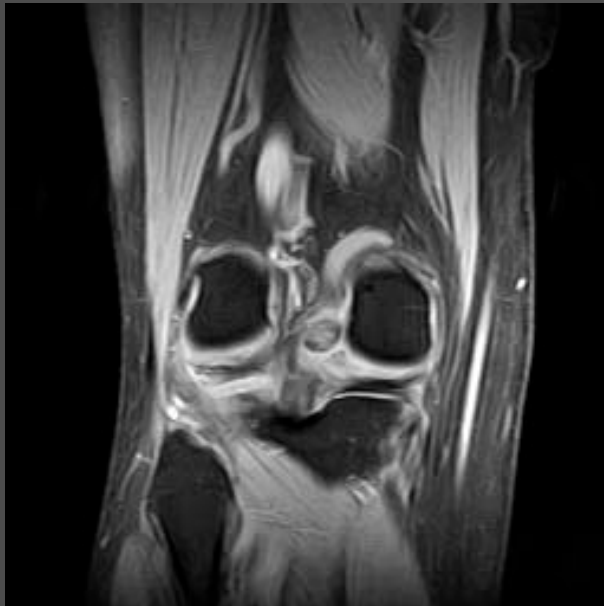

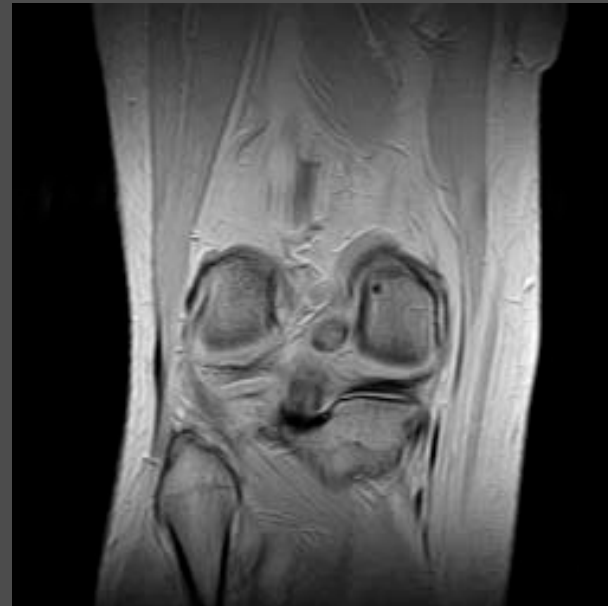

Contusion PCL

Fat Suppressed



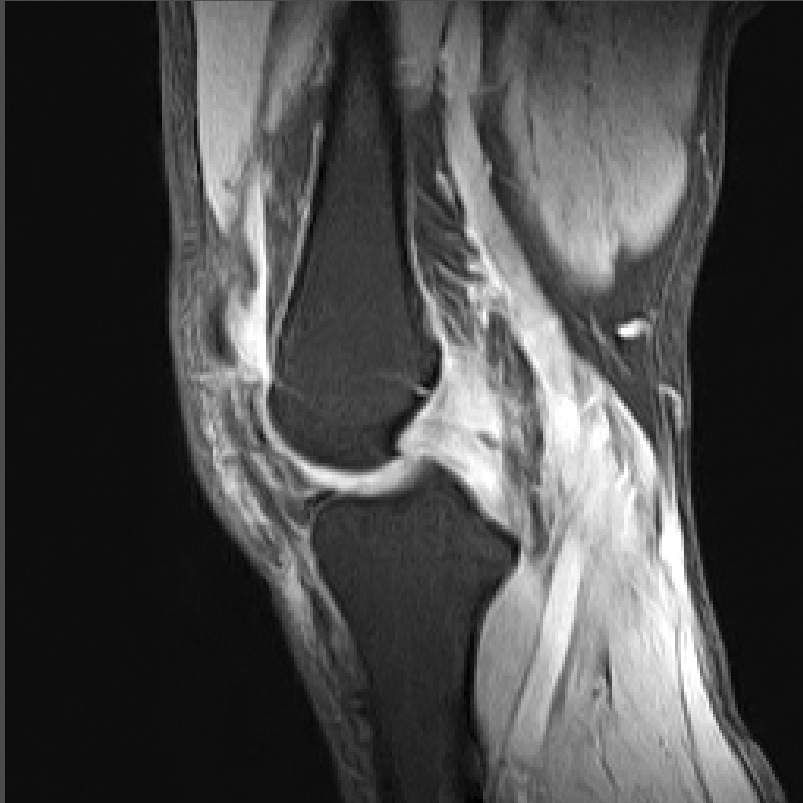

Water Suppressed



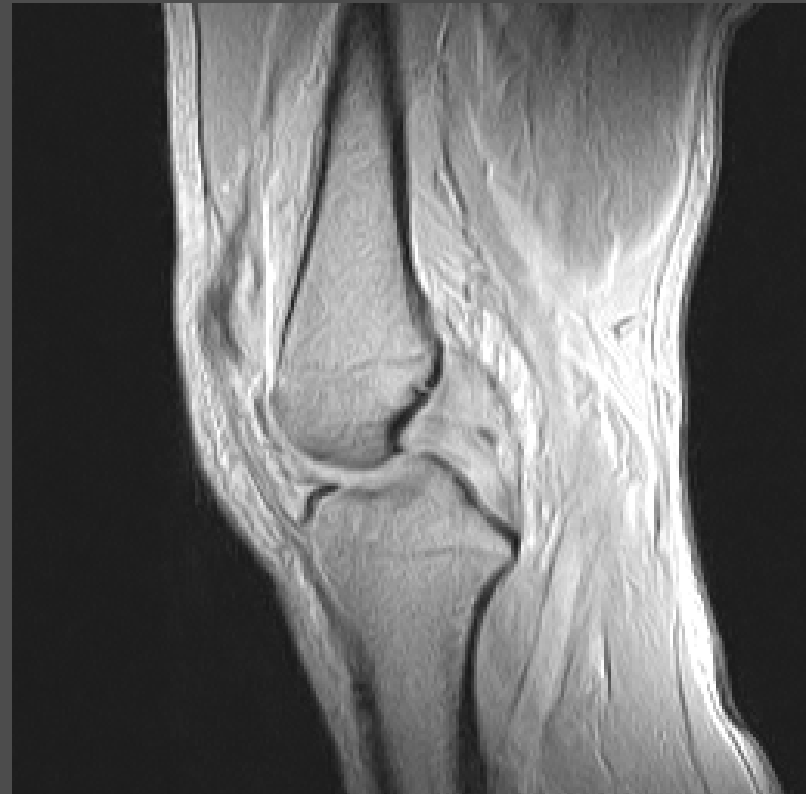

Medial meniscus tear



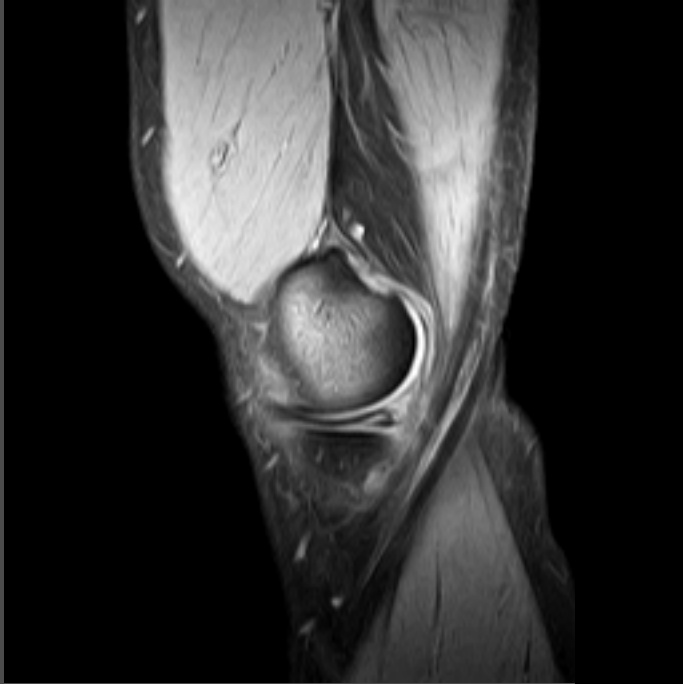

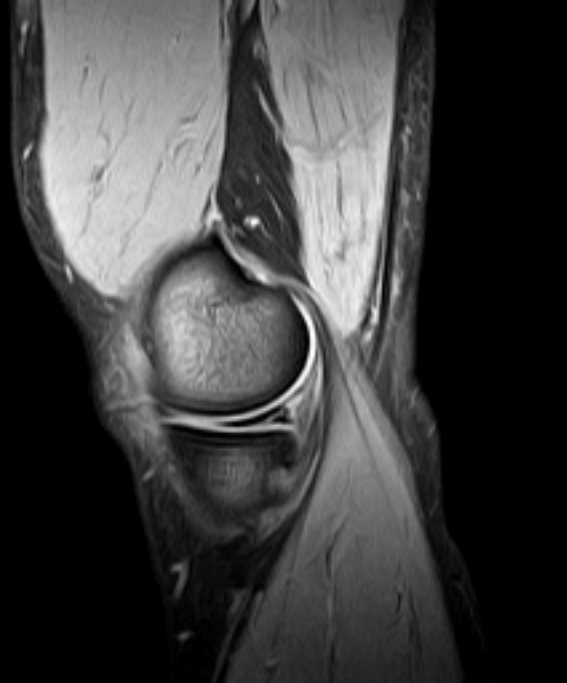

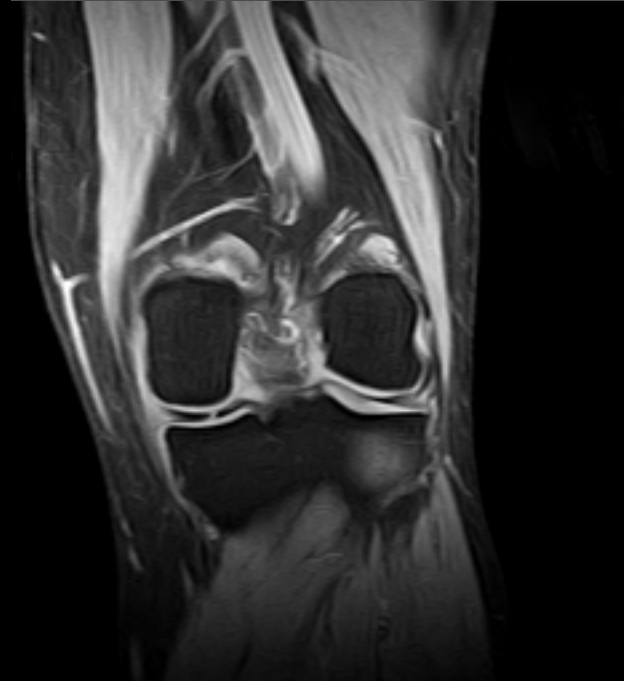

O'Donahue's Terrible triad

A.C.L. rupture
Meniscal tear
M.C.L. tear

+ Bone bruising



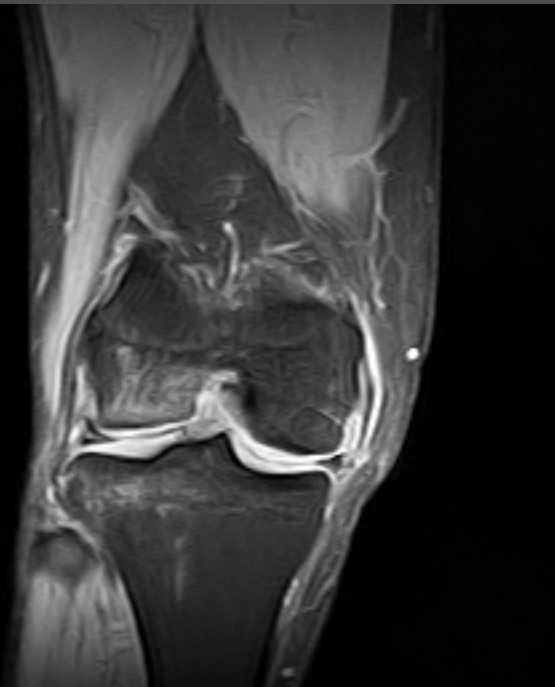

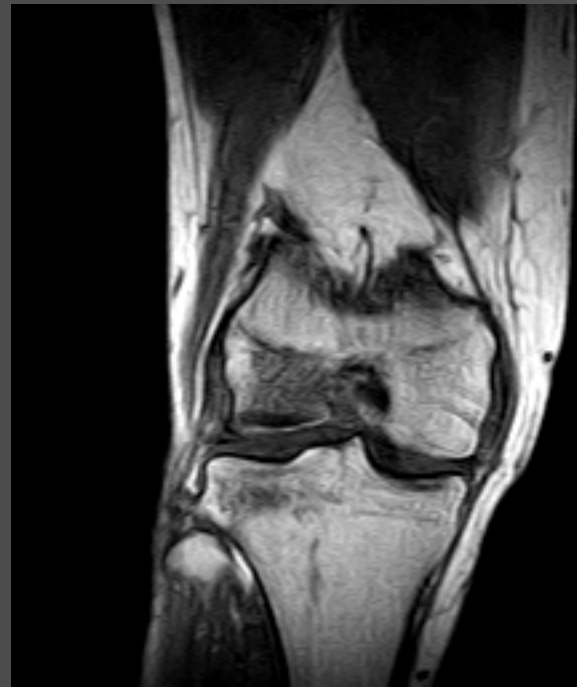

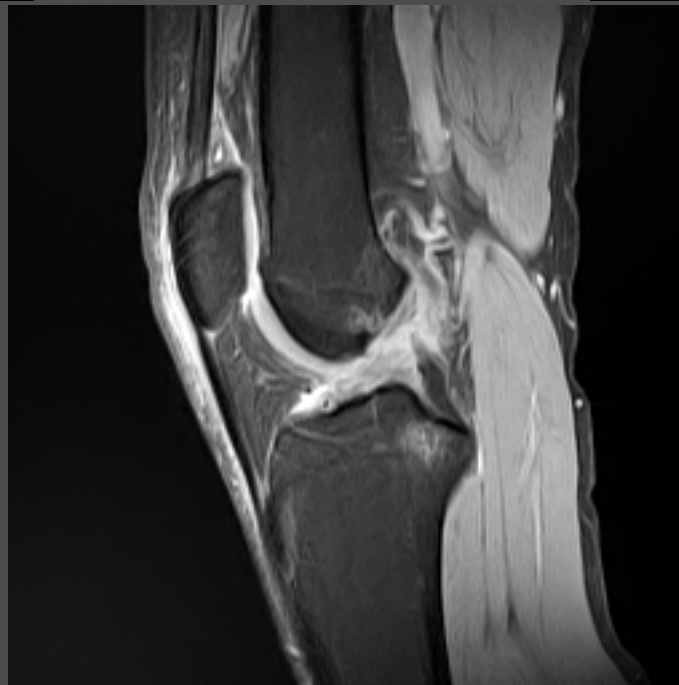

Extension



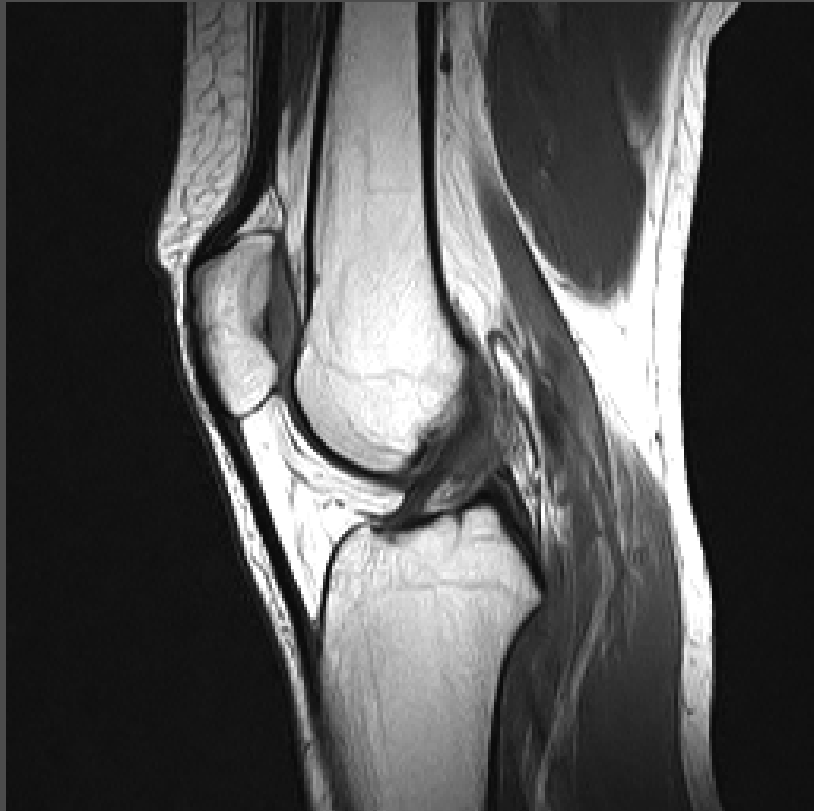

Flexion

